1/10

Figure 1.



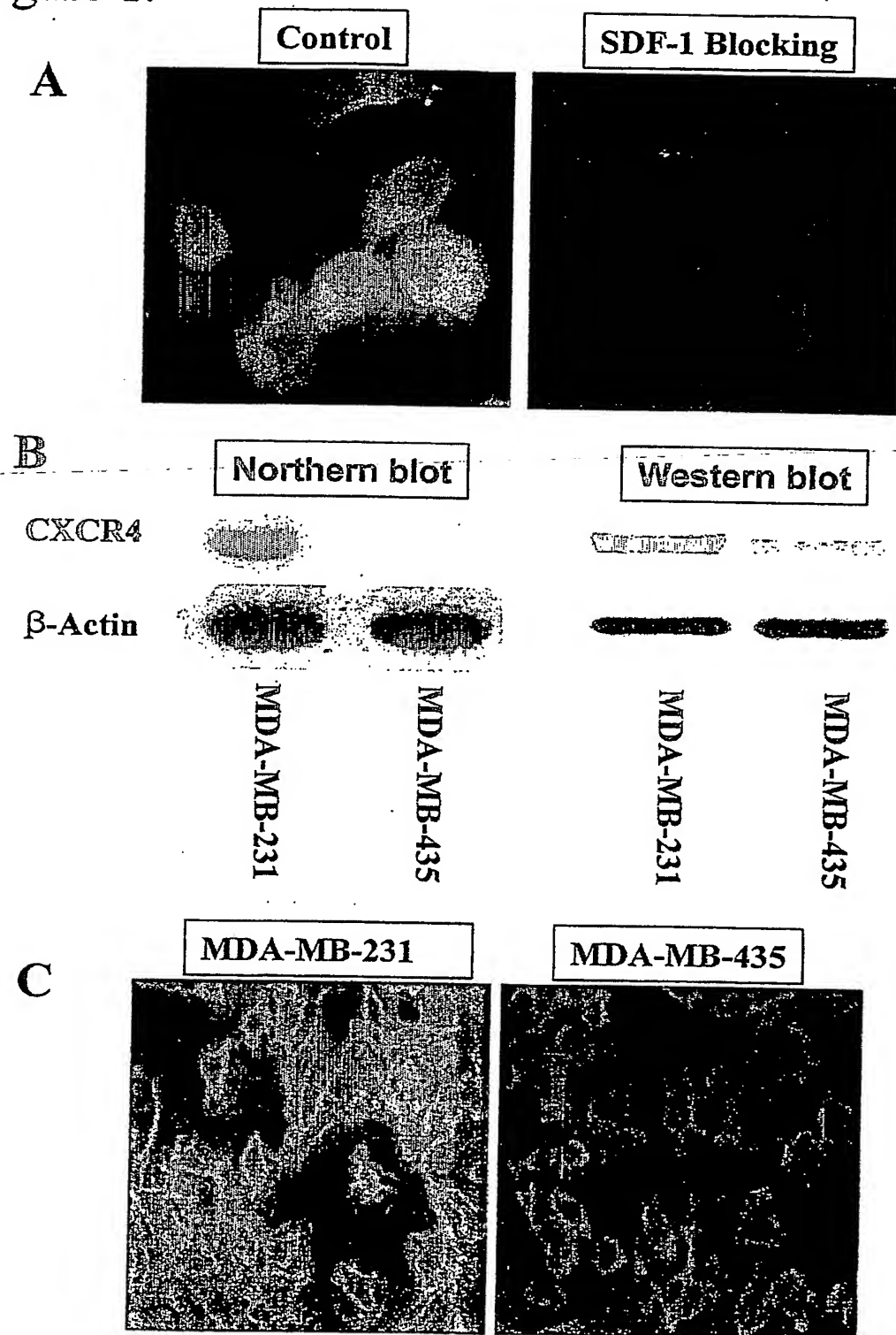

2/10

D
MDA-MB-435

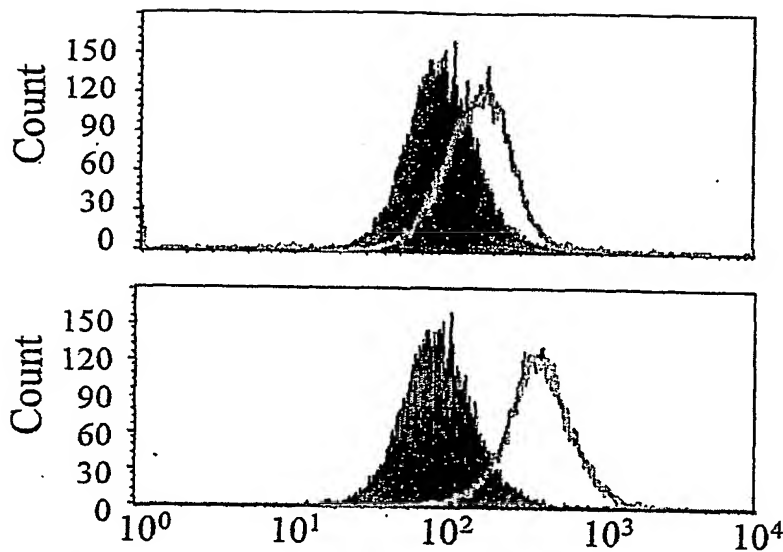

E
Primary breast tumor

Rhodamine Cytox-blue Merge



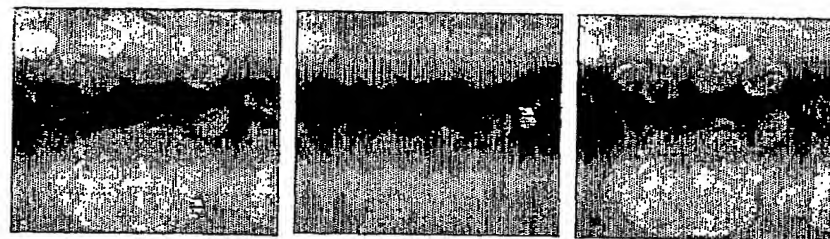

Secondary breast tumor in lymph node



DCIS

Normal breast tissue



3/10

Figure 2.

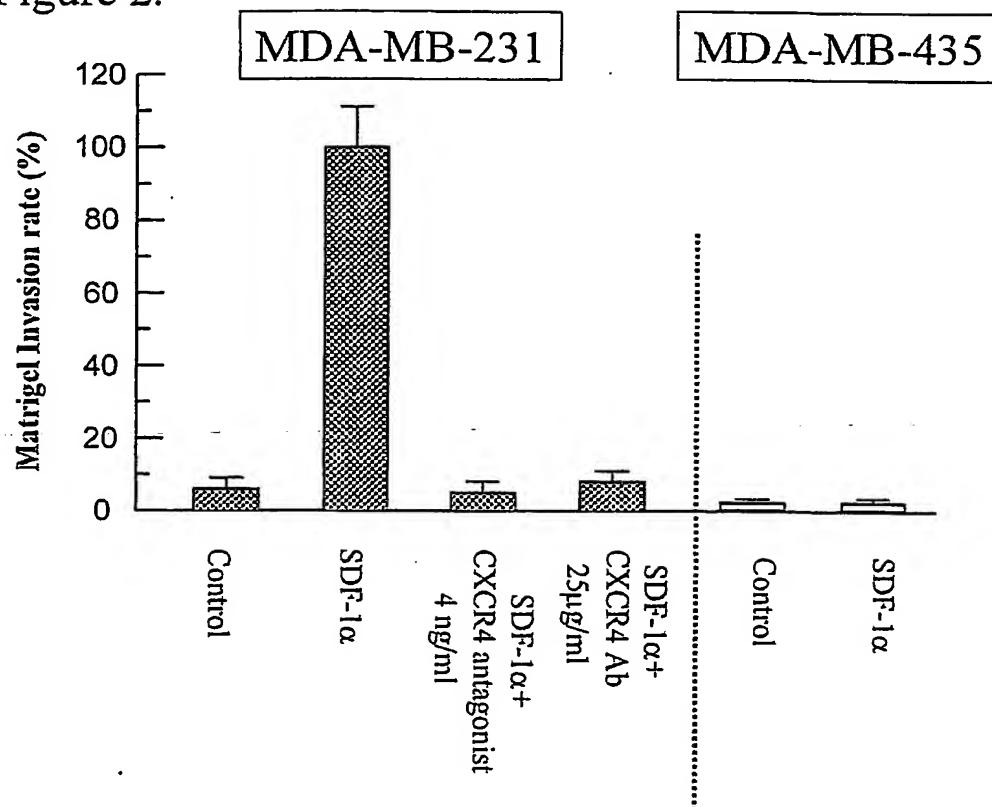

4/10

Figure 3.

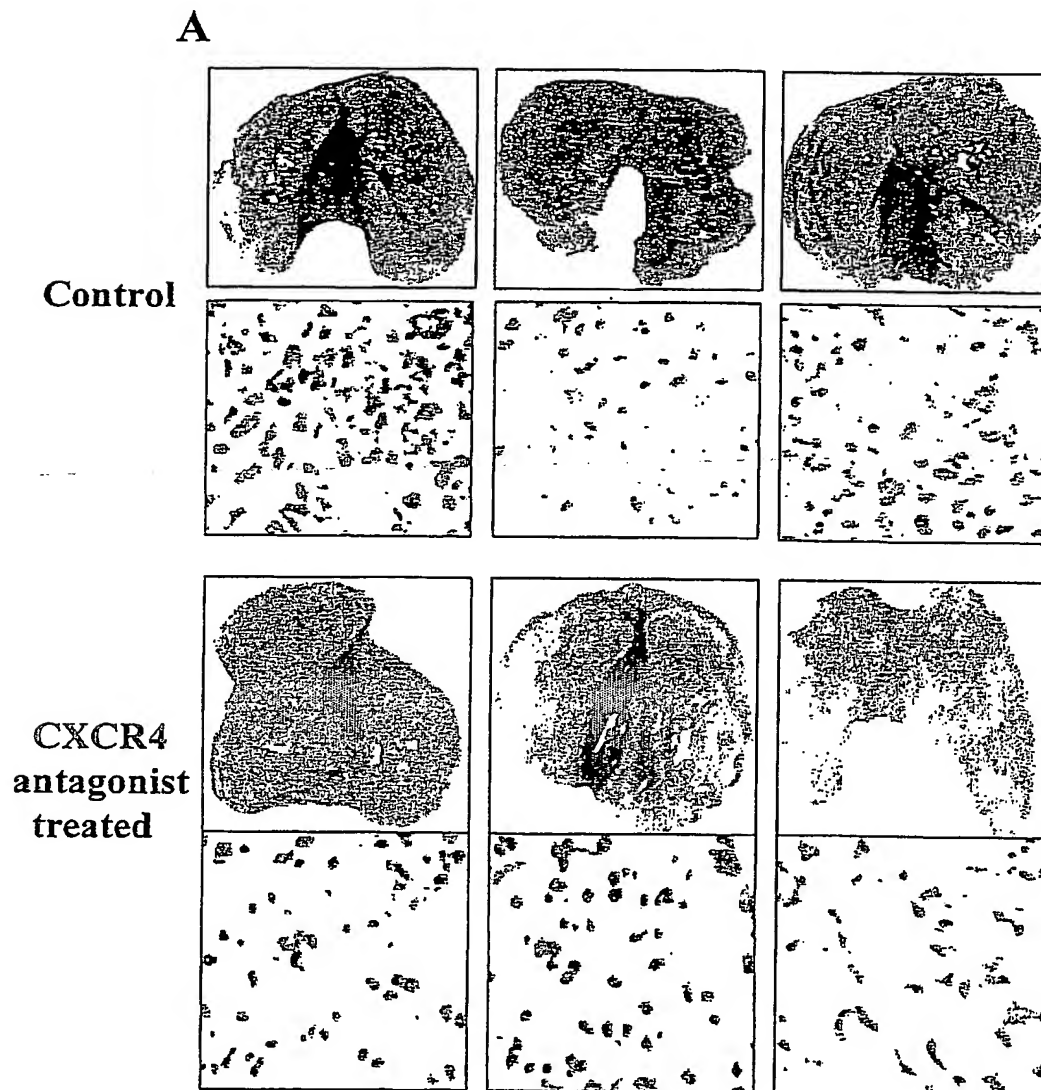

5/10

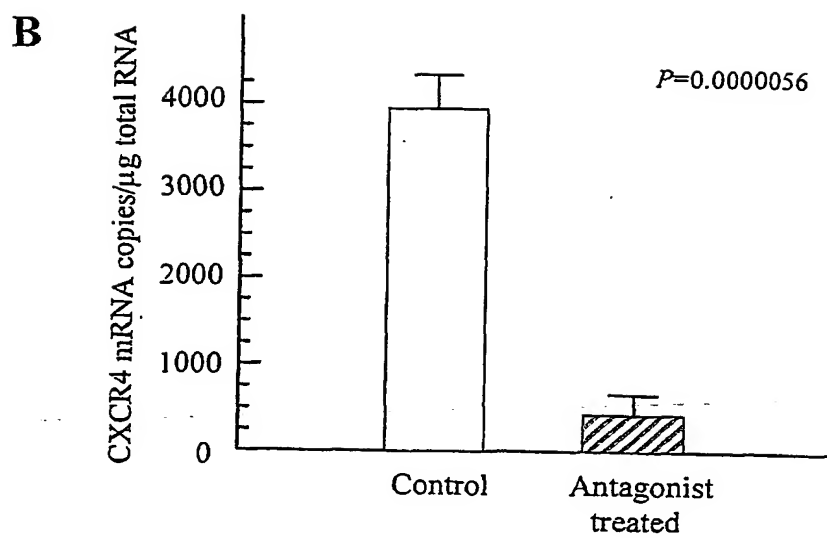

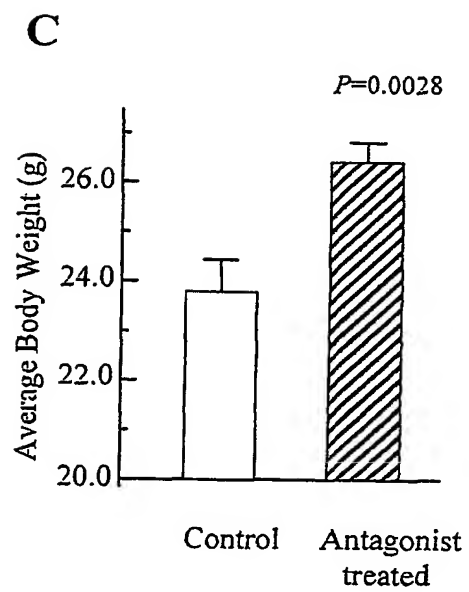

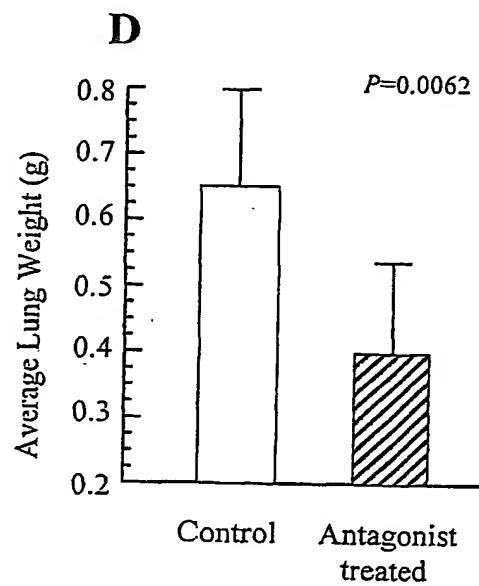

6/10

Figure 4.

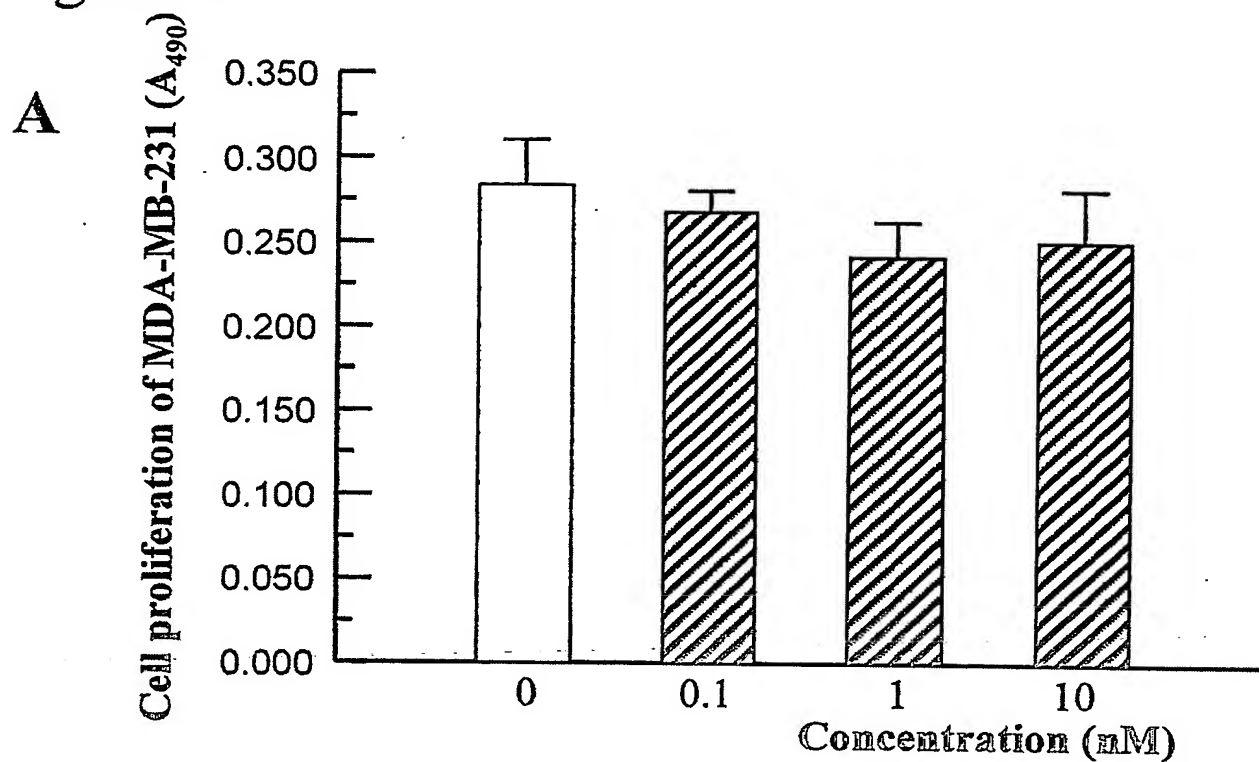

**B**

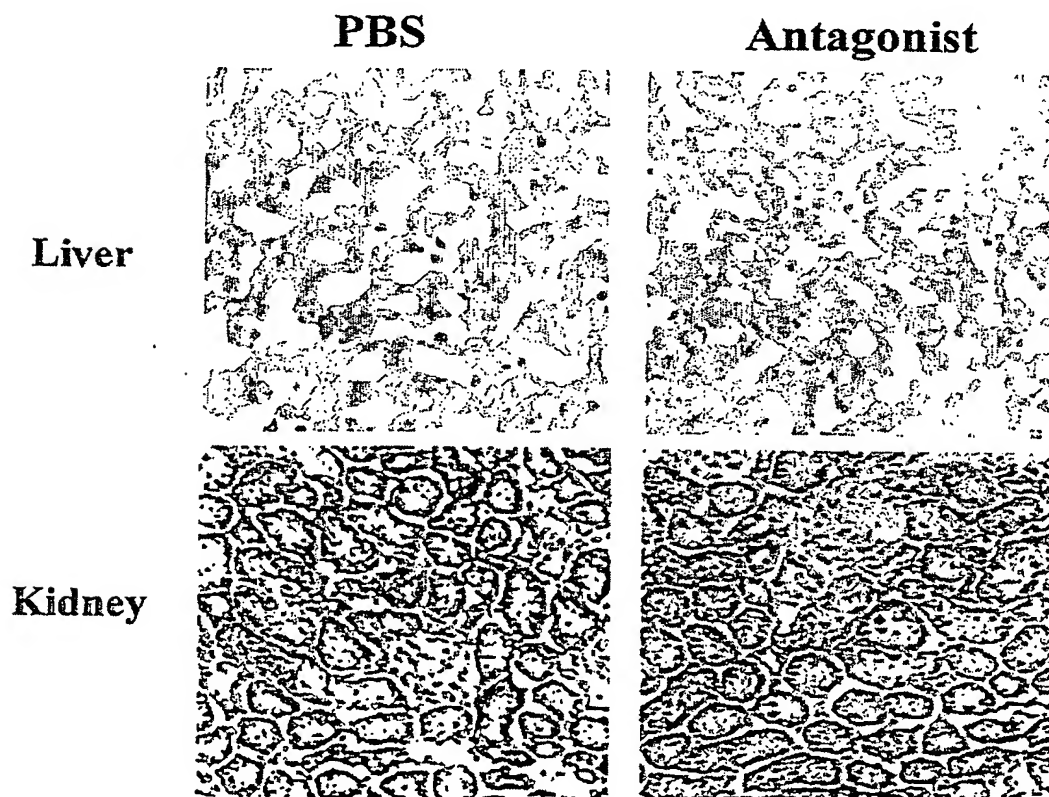

7/10



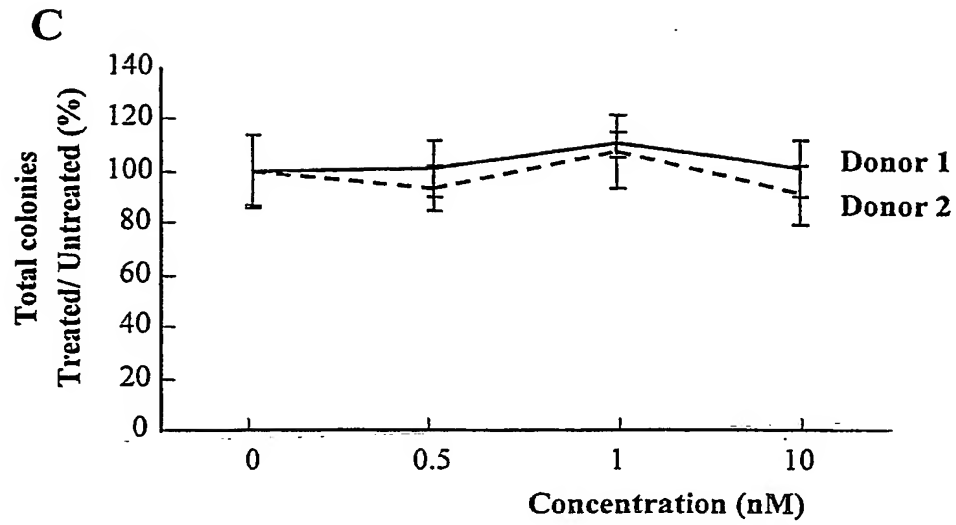

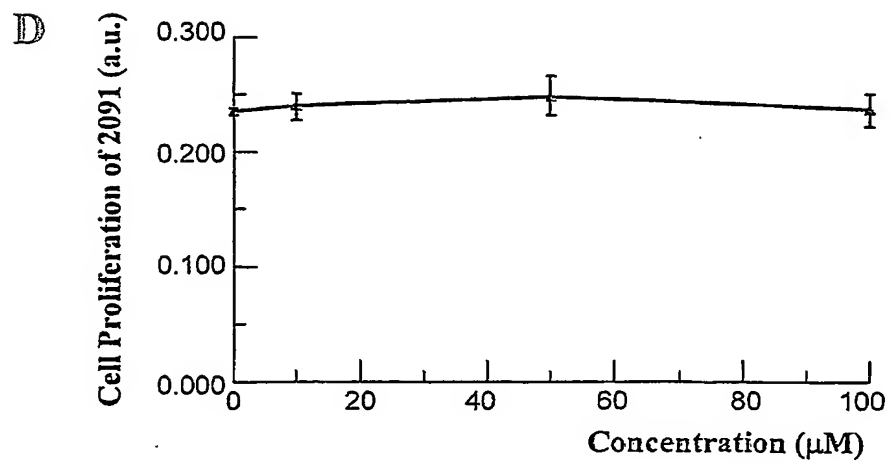

8/10

Figure 5**a**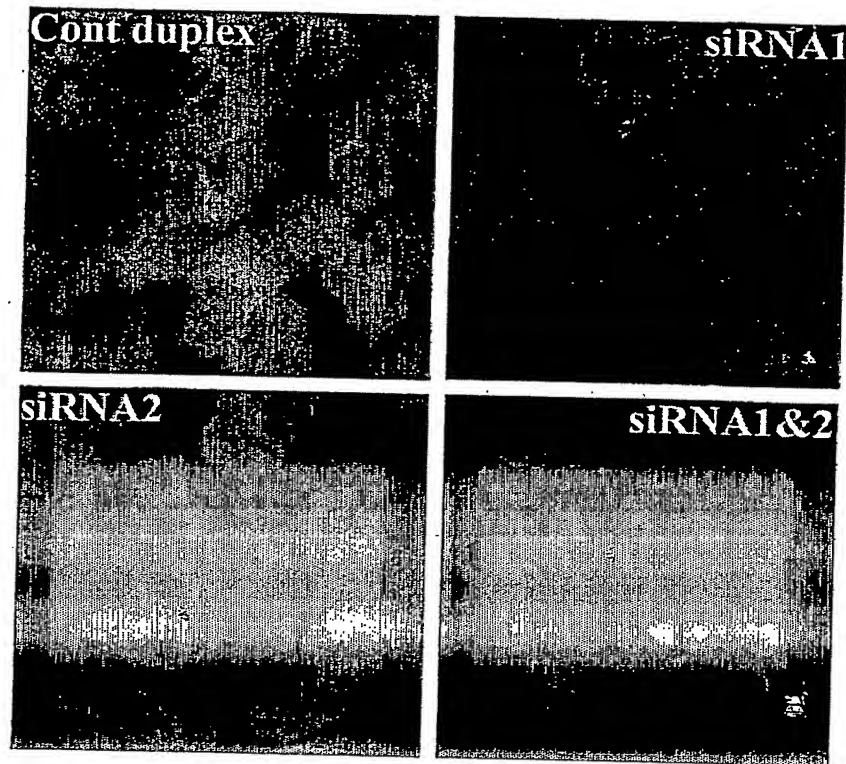 **b**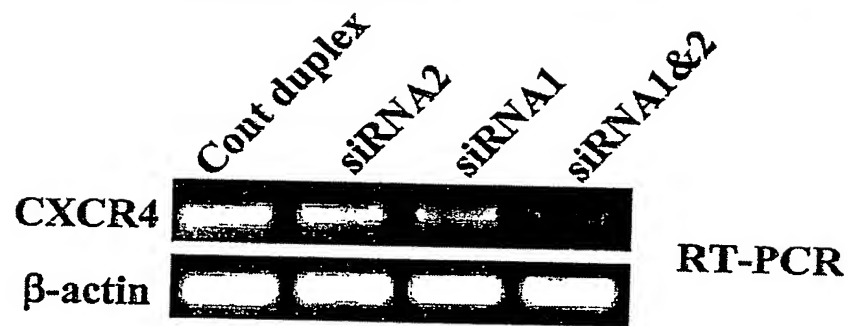 **c**

9/10

Figure 6

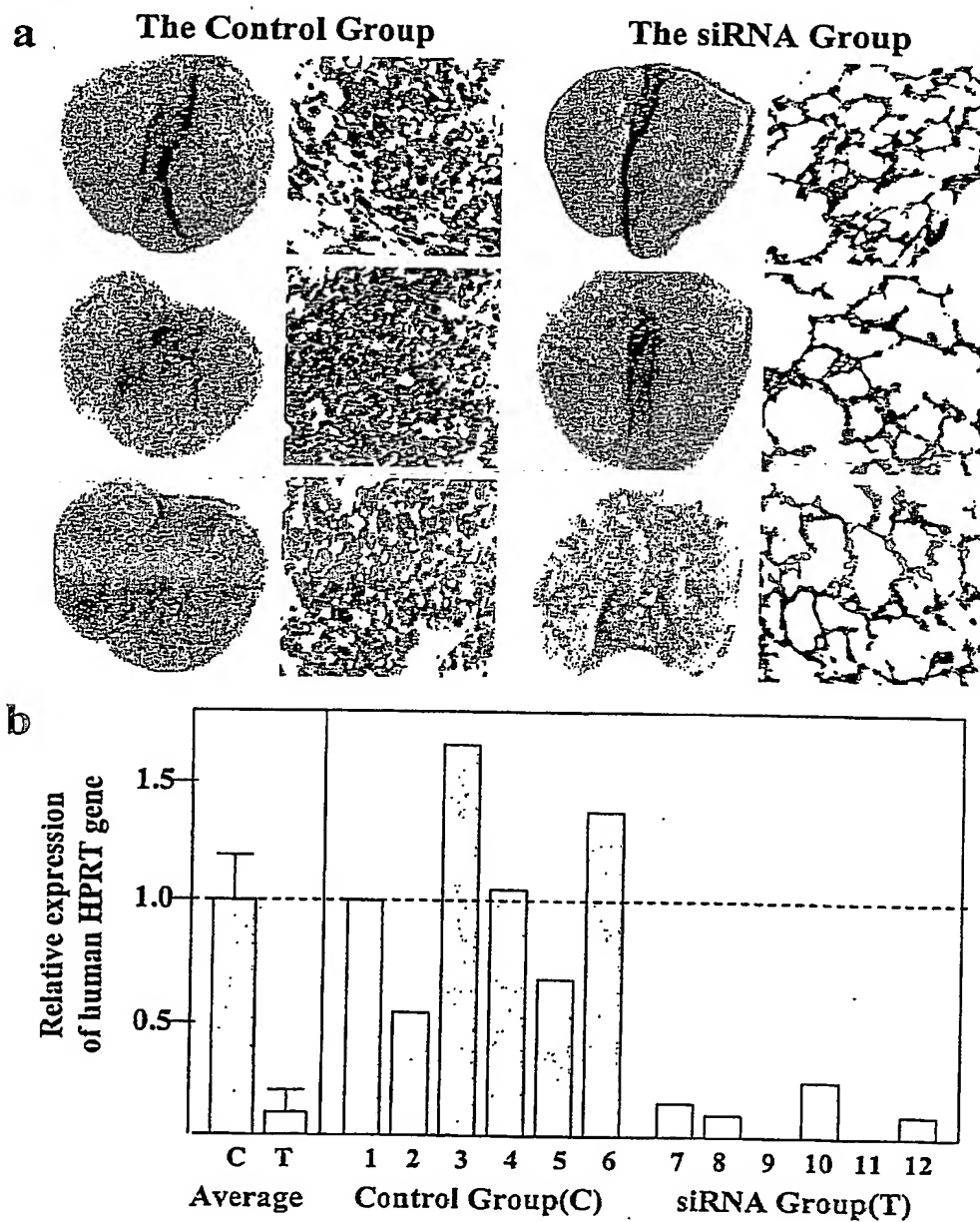

10/10

Figure 7**a**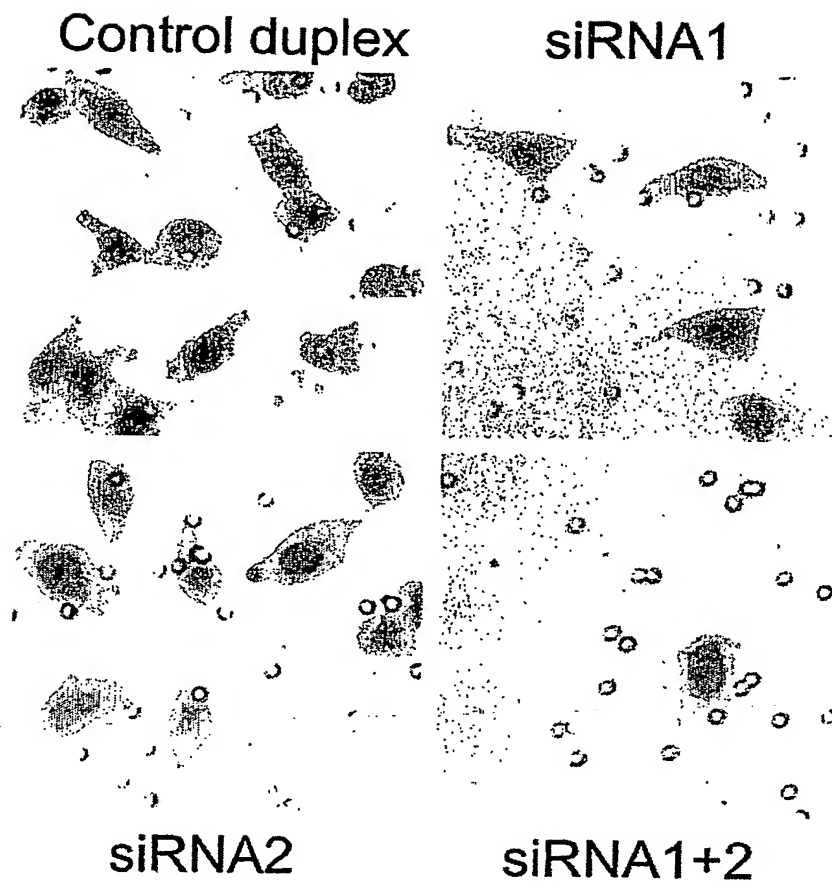 **b**